What is the best diagnosis?

- A. Halo nevus
- B. Lichen planus-like keratosis
- C. Cutaneous lymphadenoma
- D. Nodular Lymphadenoma
- E. Arthropod bite

Halo Nevus

Pearls



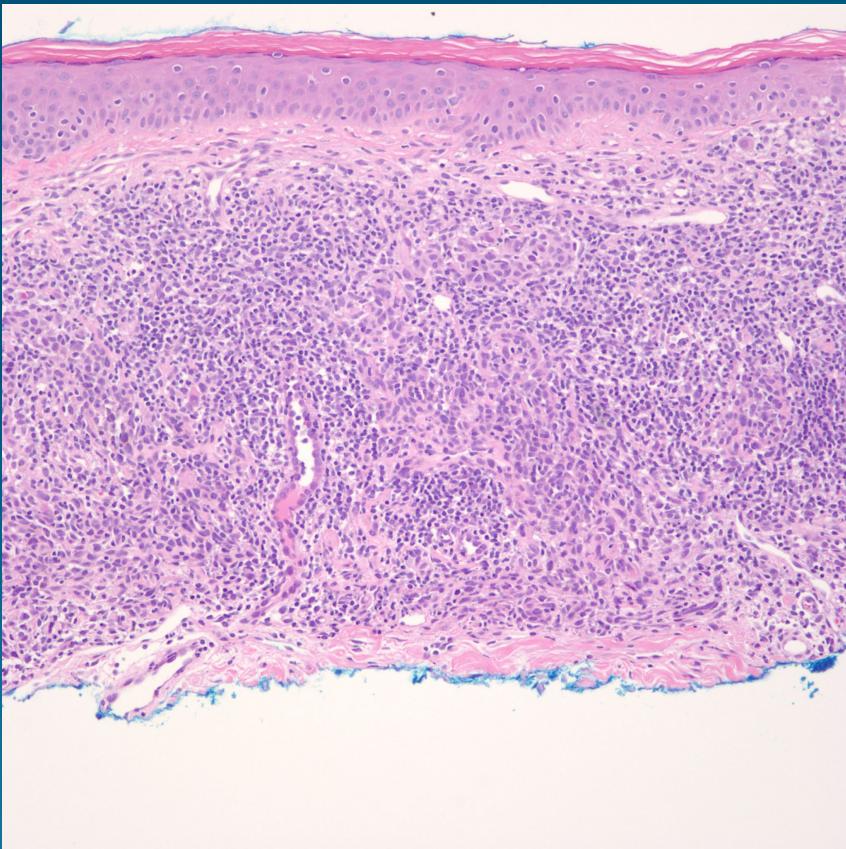

- Apply similar histopathological criteria to grade the degree of cytologic and architectural atypia for the melanocytic component
- May require IHC stains to separate melanocytes from lymphoid cells